

Exhibit 17



Name THANKLEFF, Seymour

Autopsy No. 3281-58

Age 62 Race WH Sex M

Date 10/17/88 — 10/30/133v PWT: DR. V. ASHMC MD
PATHOLOGIST

CC# 88-46/042

[5'11" - 213#]

scar surgical →

scar surgical →

open wound →

Norman Ben
10/18/133v



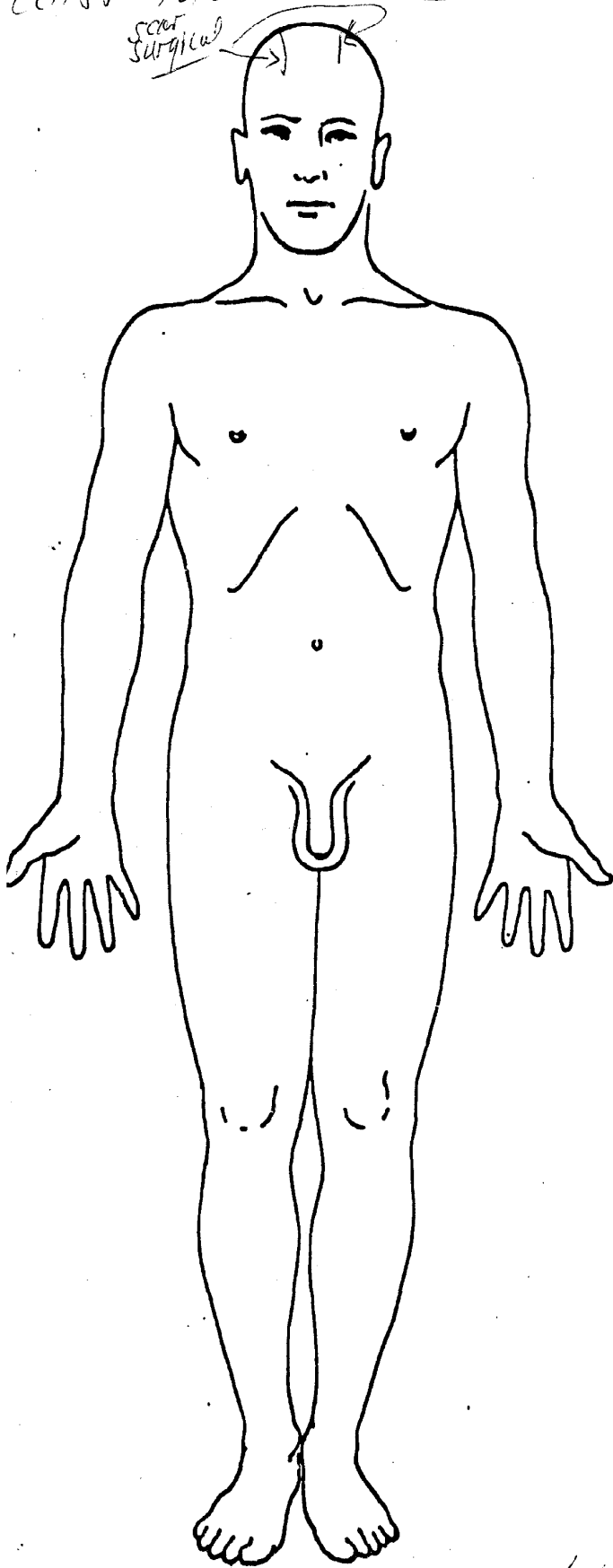

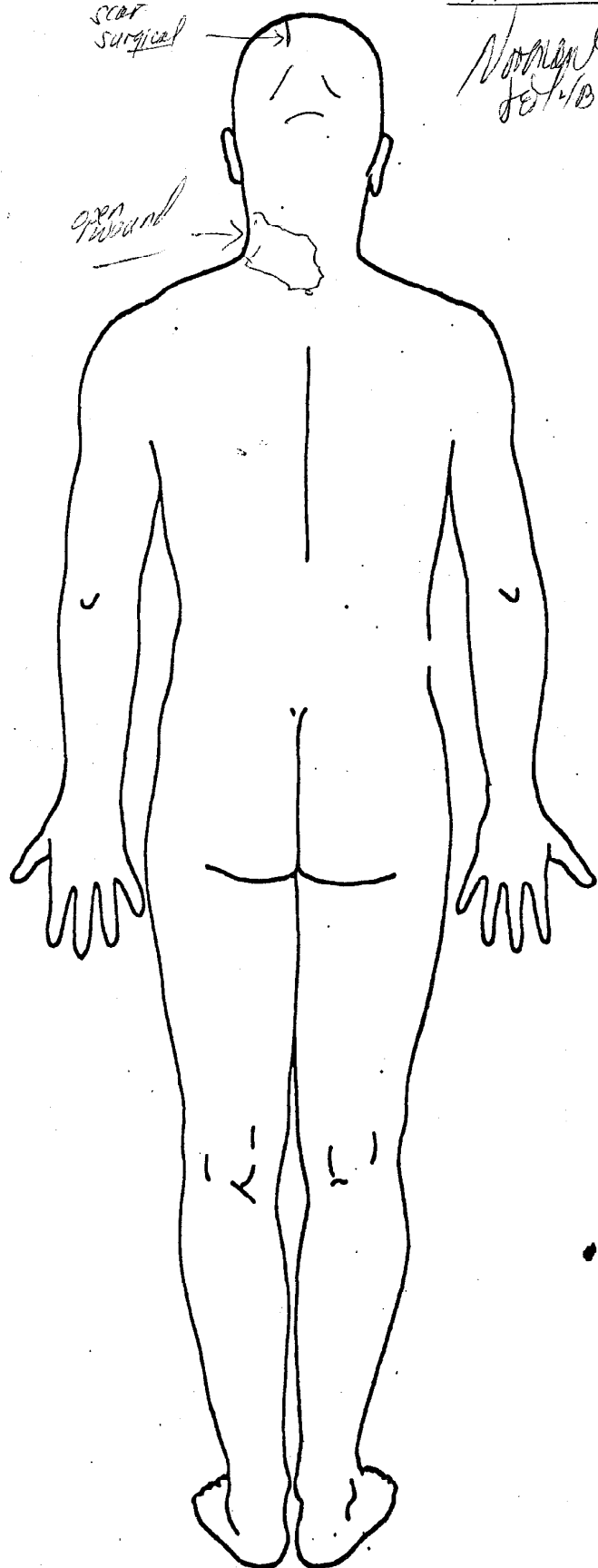

Cal. No. 44-1-006-00

DEATH: 10/6/88 @ 2:05 - SP TRAIN - MA

SCPD001318



Name TANKLEFF, Seymour Autopsy No. 3281-88

Age _____ Race _____ Sex _____ Date 10 17 18

CE#88-461042



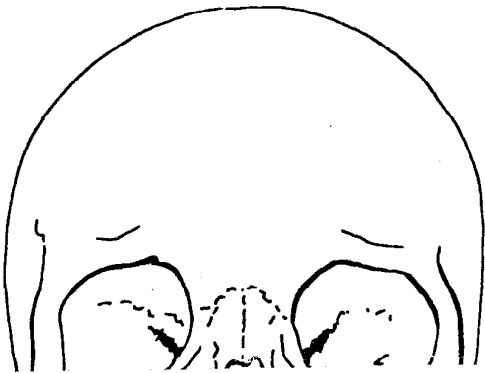

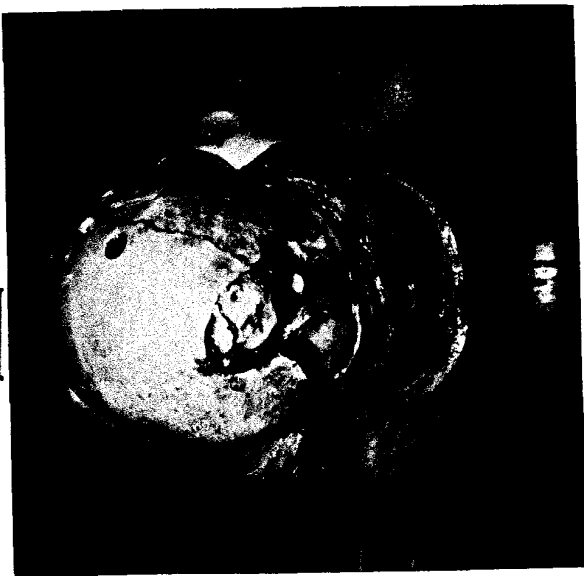

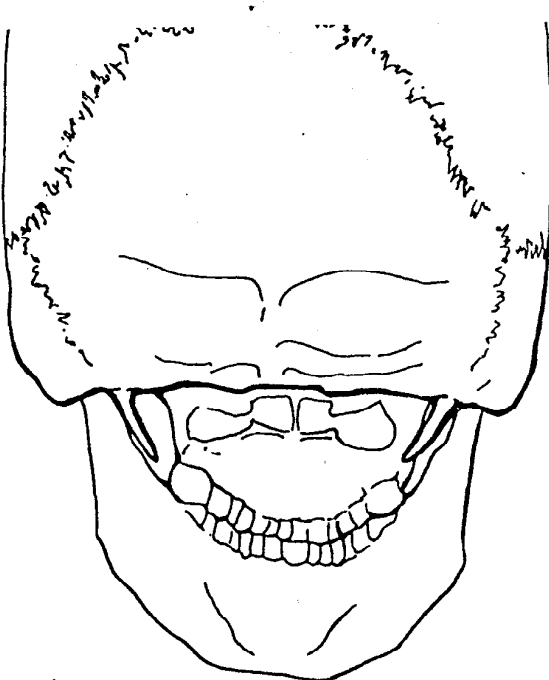

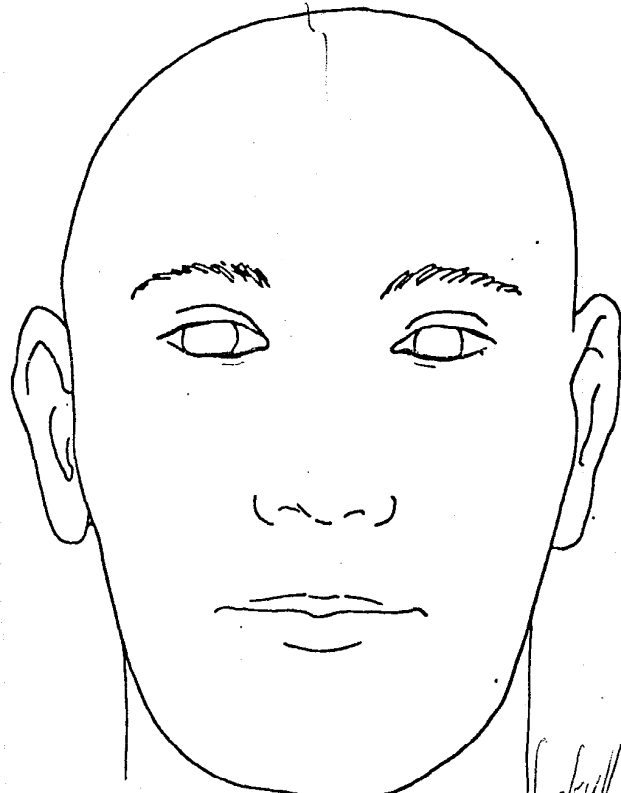

Skull fracture
w/ fragments



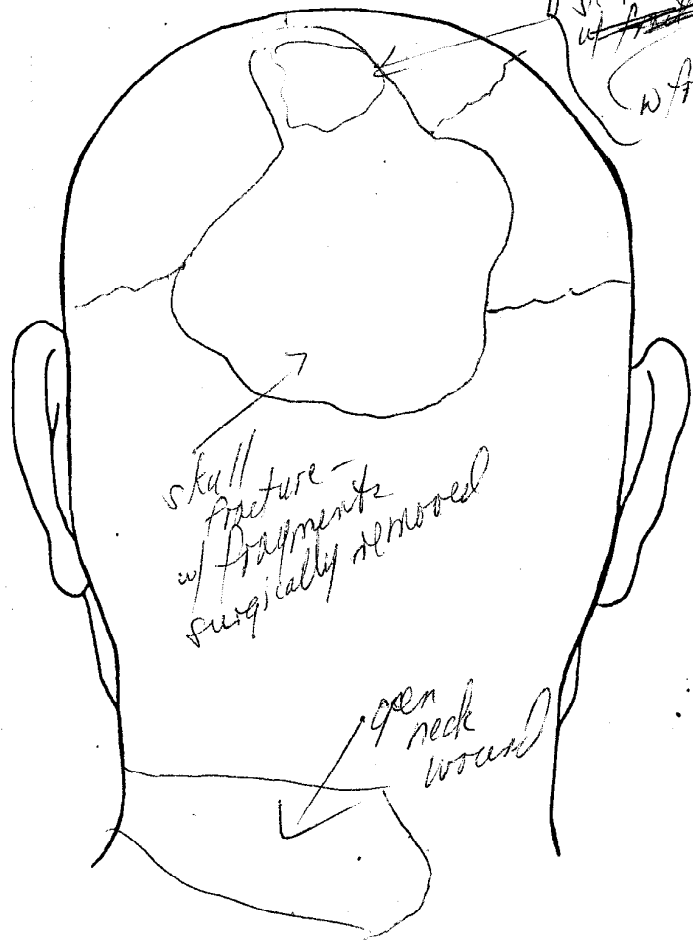

skull fracture -
w/ fragments
surgically removed

open neck wound

1000 surface and skeletal anatomy, superior view, inferior view of neck

Name THANKLEFF, Seymour -

Autopsy No. 3181-88

Age _____ Race _____ Sex _____

Date 10/7/88

ce# 88-461042



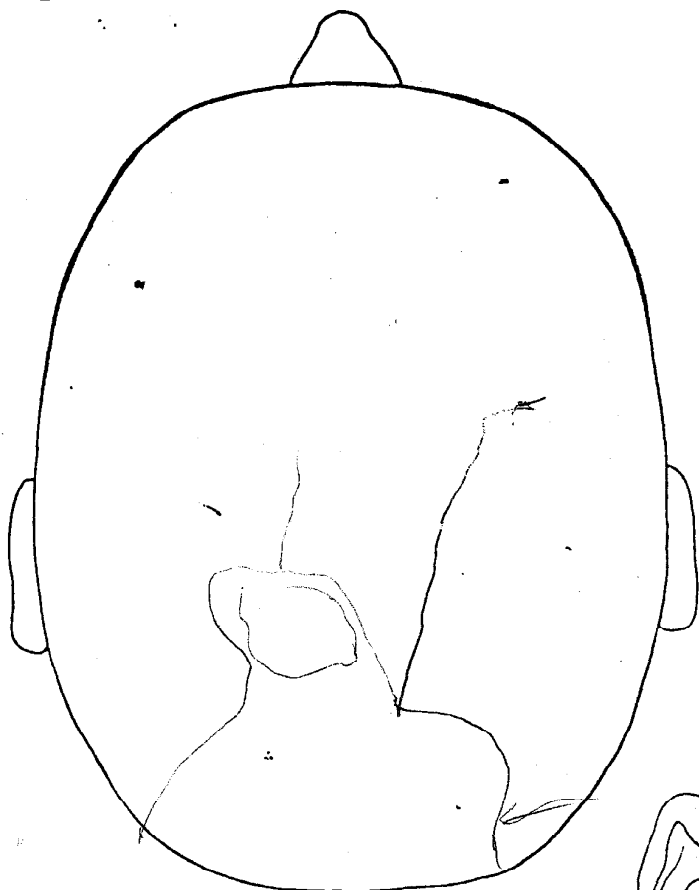

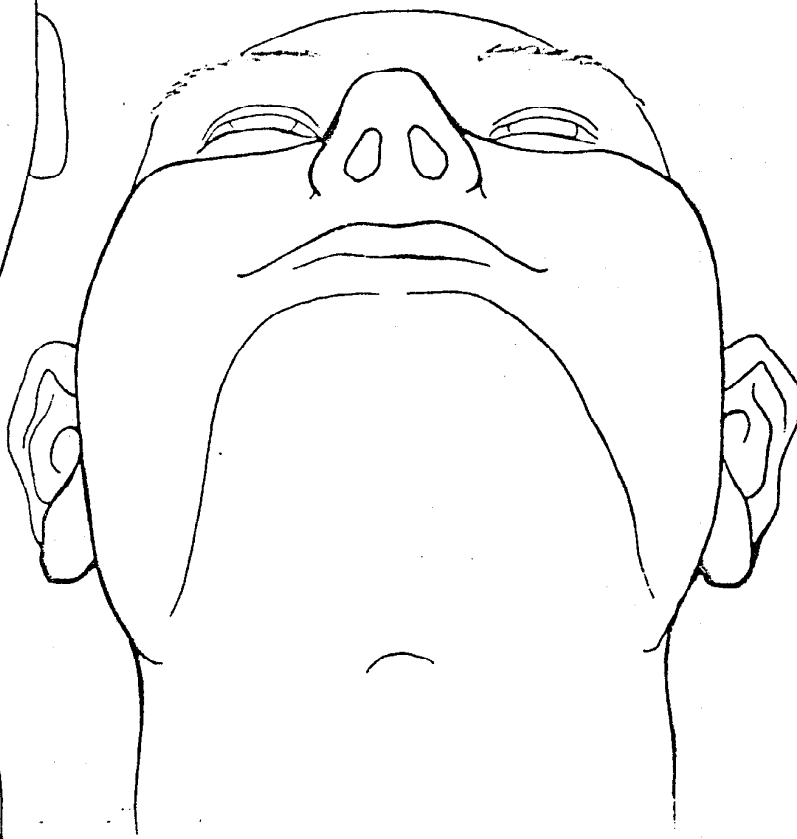

GER. NO. 44-1-016-00

SCPD001320

AME TRINIEE GAY STATE CASE NO. 2016-0326
AGE 34 RACE Black SEX Female DATE 10/7/88
CE # 88-461042

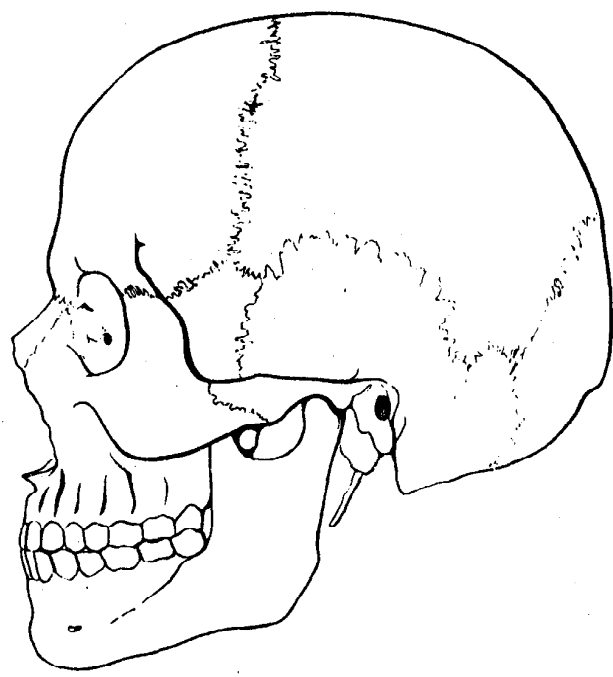

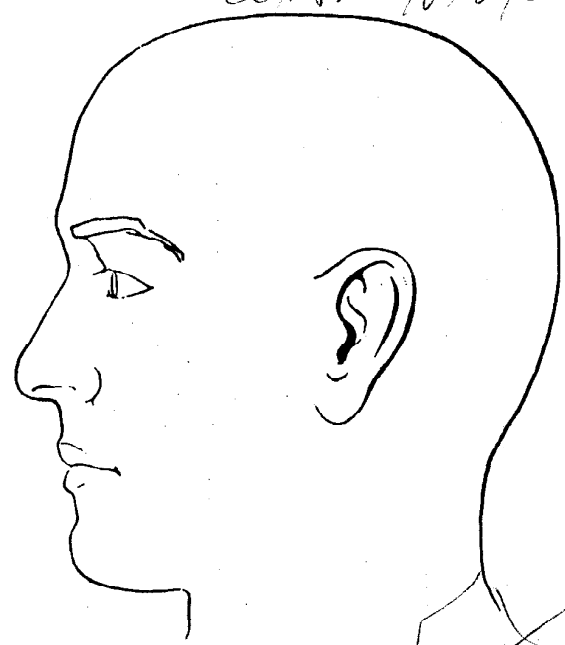

*open
neck
wound*

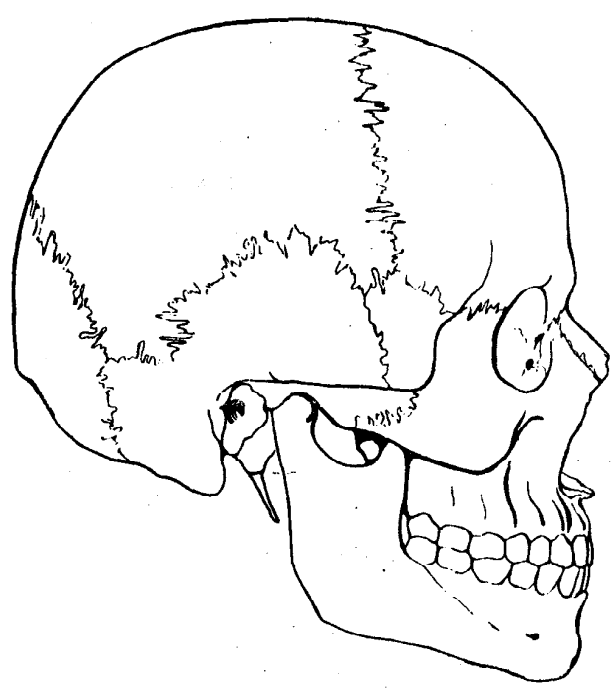

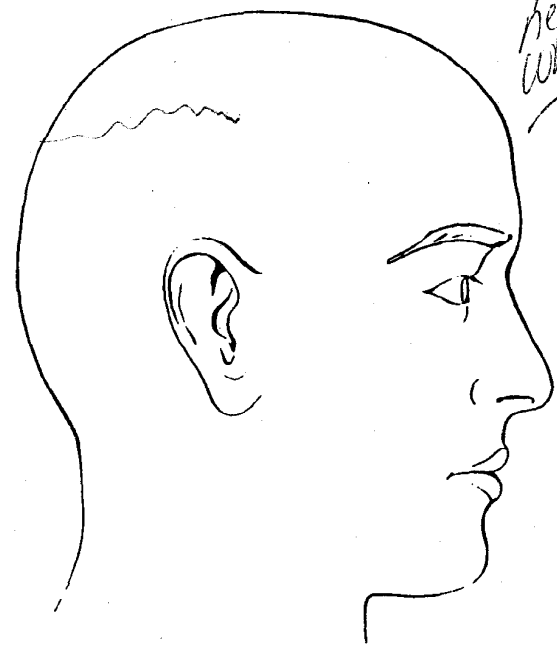

CME 012 Rev 7/83

1/2
1/2"



Depth
5/8



1/2



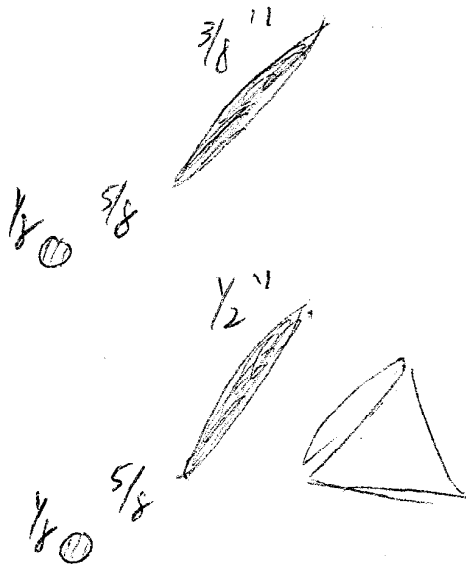

3/8

1/2

